## Personal Information

| Gender | Age | Ethnicity | Strength (Tesla) | Created            |
|--------|-----|-----------|------------------|--------------------|
| Female | 27  | Caucasian | 1.5T             | 12 Mar 2024, 10:13 |

## Summary

The brain of this person shows high deviations from the disease-free reference cohort, as indicated by an outlier index score equal to 3.32 standard deviations and a centile equal to 85%. The most important deviations are found in the Left rostral middle frontal gyrus, Right thalamus proper, Left caudal middle frontal gyrus, Right rostral middle frontal gyrus, and Left thalamus proper. The predicted brain age of this person is 35 years.



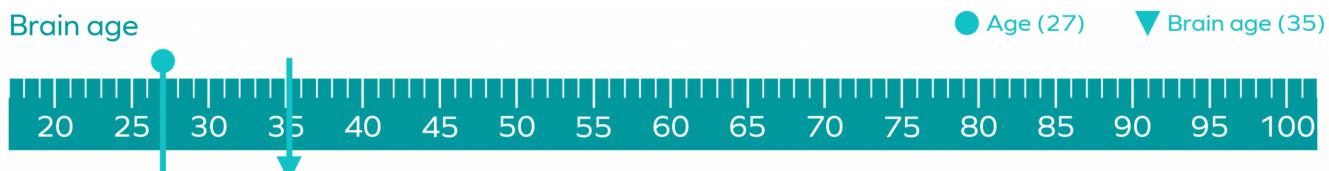

## Regional deviations from the norm



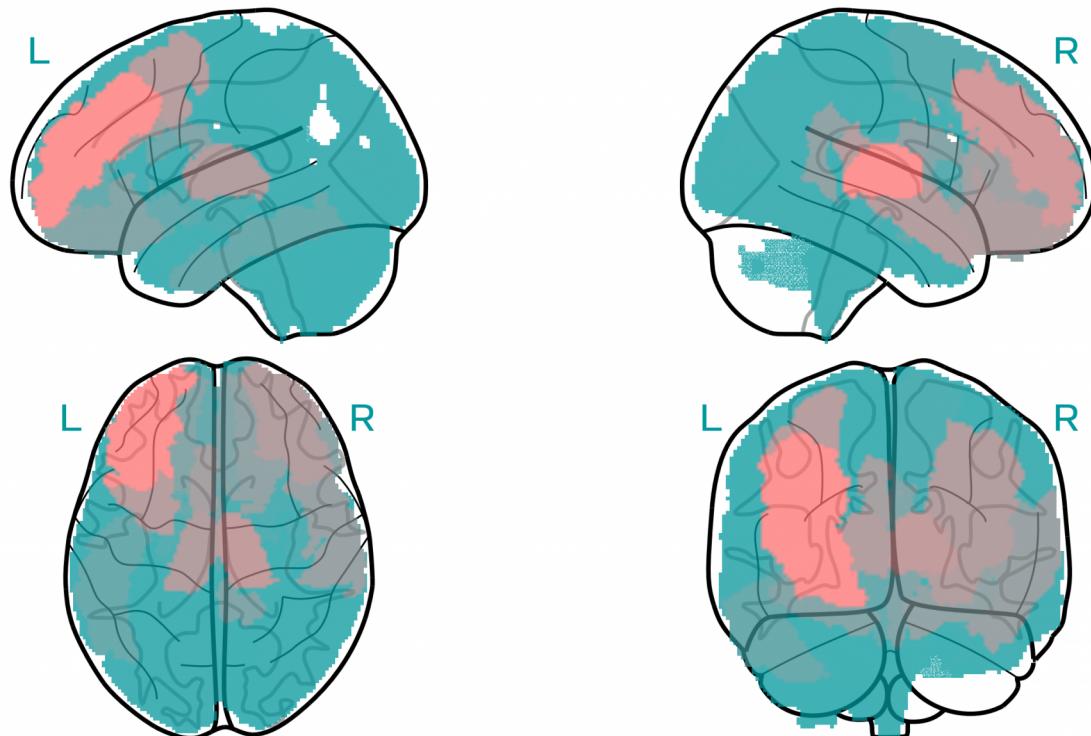

## Outlier index



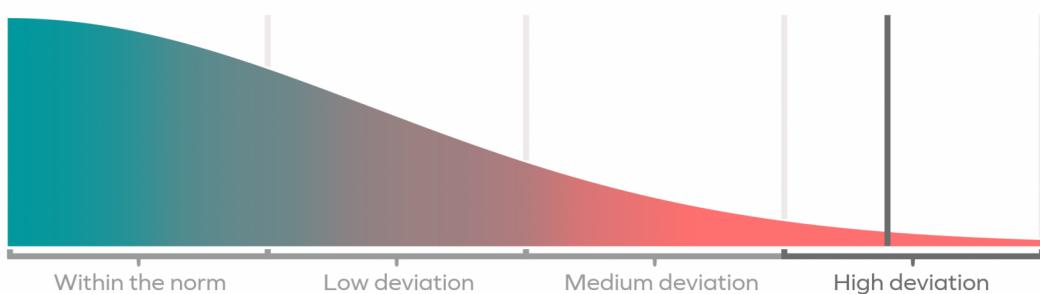

# Neurofind results ID DCAJKRK

## Regional deviations (abs) from the norm - full list

### Left hemisphere

| Region                                     | Deviation |
|--|-----------|
| Left nucleus accumbens                     | 0.36      |
| Left amygdala                              | 0.62      |
| Left caudate                               | 0.15      |
| Left cerebellum cortex                     | 0.30      |
| Left cerebellum white matter               | 0.39      |
| Left hippocampus                           | 0.52      |
| Left inferior lateral ventricle            | 0.43      |
| Left lateral ventricle                     | 0.72      |
| Left pallidum                              | 1.84      |
| Left putamen                               | 0.54      |
| Left thalamus proper                       | 6.65      |
| Left ventral diencephalon                  | 1.43      |
| Left banks of the superior temporal sulcus | 0.29      |
| Left caudal anteri or cingulate            | 5.60      |
| Left caudal middle frontal gyrus           | 7.47      |
| Left cuneus cortex                         | 0.80      |
| Left entorhinal cortex                     | 0.51      |
| Left frontal pole                          | 1.75      |
| Left fusiform gyrus                        | 0.66      |
| Left inferior parietal cortex              | 0.01      |
| Left inferior temporal gyrus               | 2.46      |
| Left insula                                | 0.37      |
| Left isthmus-cingulate cortex              | 0.37      |
| Left lateral occipital cortex              | 0.68      |
| Left lateral orbital frontal cortex        | 3.54      |
| Left lingual gyrus                         | 0.64      |
| Left medial orbital frontal cortex         | 2.43      |
| Left middle temporal gyrus                 | 0.71      |
| Left paracentral lobule                    | 0.56      |
| Left parahippocampal gyrus                 | 0.65      |
| Left pars opercularis                      | 0.54      |
| Left pars orbitalis                        | 1.88      |
| Left pars triangularis                     | 0.40      |
| Left pericalcarine cortex                  | 0.71      |
| Left postcentral gyrus                     | 0.10      |
| Left posterior cingulate cortex            | 0.46      |
| Left precentral gyrus                      | 0.48      |
| Left precuneus cortex                      | 0.11      |
| Left rostral anterior cingulate cortex     | 2.41      |
| Left rostral middle frontal gyrus          | 11.14     |
| Left superior frontal gyrus                | 0.67      |
| Left superior parietal cortex              | 0.68      |
| Left superior temporal gyrus               | 0.57      |
| Left supramarginal gyrus                   | 0.24      |
| Left temporal pole                         | 0.28      |
| Left transverse temporal cortex            | 0.52      |

### Right hemisphere

| Region                                      | Deviation |
|---|-----------|
| Right nucleus accumbens                     | 0.20      |
| Right amygdala                              | 0.05      |
| Right caudate                               | 0.32      |
| Right cerebellum cortex                     | 0.09      |
| Right cerebellum white matter               | 0.22      |
| Right hippocampus                           | 0.58      |
| Right inferior lateral ventricle            | 1.78      |
| Right lateral ventricle                     | 0.48      |
| Right pallidum                              | 0.52      |
| Right putamen                               | 0.19      |
| Right thalamus proper                       | 8.29      |
| Right ventral diencephalon                  | 0.63      |
| Right banks of the superior temporal sulcus | 0.23      |
| Right caudal anterior cingulate cortex      | 0.55      |
| Right caudal middle frontal gyrus           | 0.66      |
| Right cuneus cortex                         | 0.27      |
| Right entorhinal cortex                     | 0.22      |
| Right frontal pole                          | 0.54      |
| Right fusiform gyrus                        | 0.70      |
| Right inferior parietal cortex              | 0.71      |
| Right inferior temporal cortex              | 0.09      |
| Right insula                                | 1.50      |
| Right isthmus-cingulate cortex              | 3.28      |
| Right lateral occipital cortex              | 0.46      |
| Right lateral orbital frontal cortex        | 4.75      |
| Right lingual gyrus                         | 0.10      |
| Right medial orbital frontal cortex         | 3.40      |
| Right middle temporal gyrus                 | 0.69      |
| Right paracentral lobule                    | 0.49      |
| Right parahippocampal gyrus                 | 0.57      |
| Right pars opercularis                      | 0.09      |
| Right pars orbitalis                        | 0.96      |
| Right pars triangularis                     | 4.02      |
| Right pericalcarine cortex                  | 0.09      |
| Right postcentral gyrus                     | 0.63      |
| Right posterior cingulate cortex            | 0.68      |
| Right precentral gyrus                      | 0.46      |
| Right precuneus cortex                      | 0.50      |
| Right rostral anterior cingulate cortex     | 0.68      |
| Right rostral middle frontal gyrus          | 6.65      |
| Right superior frontal gyrus                | 1.48      |
| Right superior parietal cortex              | 0.50      |
| Right superior temporal gyrus               | 5.09      |
| Right supramarginal gyrus                   | 0.64      |
| Right temporal pole                         | 0.31      |
| Right transverse temporal cortex            | 0.10      |

### Median regions

| Region                           | Deviation |
|----------------------------------|-----------|
| Third ventricle                  | 2.10      |
| Fourth ventricle                 | 0.25      |
| Brain stem                       | 0.60      |
| Corpus callosum anterior         | 0.63      |
| Corpus callosum central          | 3.31      |
| Corpus callosum middle anterior  | 2.70      |
| Corpus callosum middle posterior | 0.26      |
| Corpus callosum posterior        | 0.67      |
| Cerebrospinal fluid              | 0.21      |